

Fig. 2



Fig. 3A



Fig. 3B

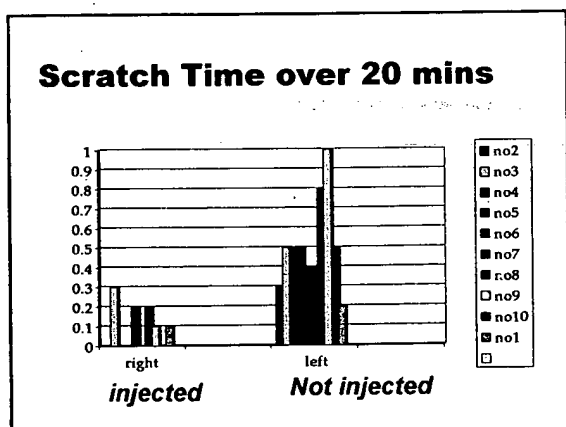

Fig. 4

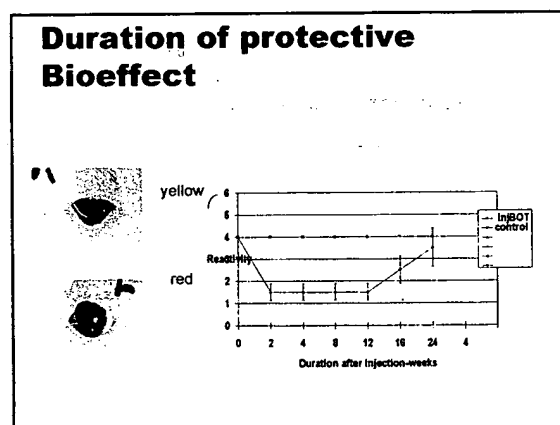

Fig. 5

allergic
blepharoconjunctivitis



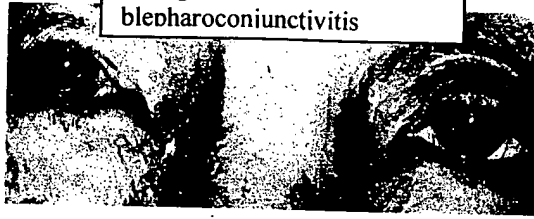

Injected eye, note less conjunctival
vasodilation, and redness, less
irritation and less itching.

Injected with type A botulinum toxin
5 LD 50 units

Fig. 6



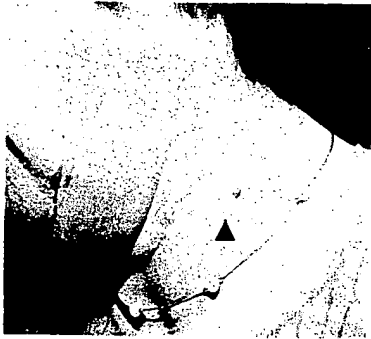

Fig. 7A

Fig. 7B



Fig. 7C

Fig. 7D



Fig. 8A



Fig. 8B